



NEILL  
ON THE  
NERVES.

94  
177

LIBRARY

. OF .

Pittsburg Academy of Medicine.

DONATED BY

*Dr. Middle's Manus*

No. 1014

*Books*

Neill, John

1845

Outlines of the nerves

THE LAMAR SOUTTER LIBRARY / UMMS




R09019 59895











Digitized by the Internet Archive  
in 2010 with funding from  
Boston Library Consortium Member Libraries



OUTLINES  
OF  
THE NERVES:

WITH SHORT DESCRIPTIONS.

---

DESIGNED FOR THE USE OF MEDICAL STUDENTS.

---

BY JOHN NEILL, M.D.,

Demonstrator of Anatomy in the University of Pennsylvania, Physician to Wills's Hospital,  
Lecturer on Anatomy, etc., etc., etc.

---

PHILADELPHIA:

ED. BARRINGTON AND GEO. D. HASWELL.

1845.

no 014  
1014

*revised*

194  
N 317

ENTERED, according to act of Congress, in the year 1845, by BARRINGTON AND HASWELL, in the Clerk's office of the District Court for the Eastern District of Pennsylvania.

170 100

TO

WILLIAM GIBSON, M.D.,

PROFESSOR OF SURGERY IN THE UNIVERSITY OF PENNSYLVANIA,

THESE PAGES

ARE RESPECTFULLY INSCRIBED.

1014



# INDEX.

	PAGE		PAGE
Abdomino-Crural - - -	26	Gangliiform Plexus - - -	18
Accessorius - - -	10	Glosso-Pharyngeal - - -	10, 17
Anterior Crural - - -	27	Gluteal - - -	28
Anterior Cutaneous - - -	27	Great Splanchnic - - -	21
Anterior Dental - - -	13	Gustatory - - -	15
Anterior Tibial - - -	29		
Auditorius - - -	10, 17	Hypogastric Plexus - - -	22
Axillary - - -	24	Hypoglossal - - -	10, 19
Axillary plexus - - -	24		
		Inferior Cardiac - - -	21
Brachial Plexus - - -	24	Inferior Dental - - -	15
Buccal - - -	16	Inferior Laryngeal - - -	18
		Inferior Long Pudendal - - -	28
Cardiac Plexus - - -	21	Inferior Maxillary - - -	12
Casserian Ganglion - - -	12	Infra-Orbital - - -	13
Cervico-Facial - - -	16	Intercosto-Humeral - - -	26
Cervical Nerves - - -	23-24	Internal Cutaneous (arm) - - -	25
Cervical Plexus - - -	16	Internal Cutaneous (leg) - - -	27
Chorda Tympani - - -	14	Internal Nasal - - -	12
Ciliary branch - - -	11	Internal Peroneo-Cutaneous - - -	29
Ciliary Nerves - - -	11	Internal Plantar - - -	30
Circumflex - - -	24	Ischiatic - - -	28
Cloquet's Ganglion - - -	14		
Communicans Tibiæ - - -	29	Jacobson's Anastomosis - - -	20
Coronary - - -	21		
Cranial Nerves — course and dis- tribution - - -	10	Lachrymal - - -	12
Cranial Nerves — origin - - -	9	Laumonier's Ganglion - - -	15
Cutaneous Medius - - -	27	Lenticular Ganglion - - -	11
		Lumbar - - -	26
Deep Petrous - - -	14		
Descendens Noni - - -	20	Meckel's Ganglion - - -	13
Dorsal - - -	26	Median - - -	25
		Mental - - -	15
External Cutaneous (of arm) - - -	25	Middle Cardiac - - -	21
External Cutaneous (of leg) - - -	26	Motor Externus - - -	10, 15
External Peroneal - - -	29	Motor Oculi - - -	9, 11
External Peroneo-Cutaneous - - -	29	Musculo-Cutaneous - - -	25
External Plantar - - -	30	Musculo-Spiral - - -	25
External Saphenus - - -	29		
External Spermatic - - -	26	Nasal - - -	12
		Naso-palatine - - -	13
Facial - - -	10, 15	Nervi Molles - - -	20
Frontal - - -	12		
		Obturator - - -	27

	PAGE		PAGE
Olfactory - - - -	9, 10	Sciatic Plexus - - - -	27
Ophthalmic - - - -	12	Semilunar Ganglion - - - -	22
Ophthalmic Ganglion - - - -	11	Small Splanchnic - - - -	22
Opticus - - - -	9, 10	Solar Plexus - - - -	22
		Spheno-palatine - - - -	13
Patheticus - - - -	9, 12	Spinal Accessory - - - -	17, 19
Peroneal - - - -	28	Spinal Nerves - - - -	23
Pes Anserina - - - -	16	Splenic Plexus - - - -	22
Pharyngeal Plexus - - - -	18	Subscapular - - - -	24
Phrenic Nerve - - - -	23	Submaxillary Ganglion - - - -	15
Pneumogastric - - - -	10, 17	Sub-Occipital - - - -	23
Popliteal - - - -	29	Superficial Cardiac - - - -	20
Post-Auricular - - - -	16	Superficial Petrous - - - -	14
Posterior Cutaneous - - - -	28	Superficial Temporal - - - -	15
Posterior Dental - - - -	13, 14	Superior Laryngeal - - - -	18
Posterior Tibial - - - -	29	Superior Long Pudendal - - - -	28
Portio Dura - - - -	10, 15	Superior Maxillary - - - -	13
Portio Mollis - - - -	10, 17	Superior Mesenteric Plexus - - - -	22
Pterygoid - - - -	14	Superior Pharyngeal - - - -	18
Pterygo-Palatine - - - -	13	Sympathetic - - - -	20
Pulmonary Plexus - - - -	19		
		Temporo-Facial - - - -	16
Radial - - - -	25	Thoracic - - - -	24
Rami Cardiaci - - - -	18	Tracheal - - - -	19
Ramus Ciliaris - - - -	11	Trigeminus - - - -	10
Recurrent - - - -	14		
Recurrent Laryngeal - - - -	15	Ulnar - - - -	25
Renal Plexus - - - -	22		
		Vagus - - - -	10, 17
Sacral - - - -	26	Vidian - - - -	14
Saphenus - - - -	27		
Scapular - - - -	24	Wisberg's Nerves - - - -	26
Sciatic - - - -	28		

## P R E F A C E .

---

To obtain a correct *general* idea of a subject is the best means for subsequently acquiring a more accurate and extensive knowledge. Hence, in all sciences, Elementary Treatises are placed in the hands of beginners, before the fuller and more comprehensive works.

It is hoped that these Outlines will afford to Students of Medicine a simple and concise view of the Nerves, so that the most important branches may be learned without difficulty: and, in order to avoid the confusion and trouble arising from references made in the usual way, the *names* have been placed on the several filaments.

In a work of this size, it is not to be supposed that all the minutiae of the discoveries of the nervous system are to be found; much less that there should be the shadow of any thing original. If what is already known be made clear to students, and an easy mode of acquiring it be presented to them, the object

will be accomplished. Most of the Plates are altered from others, so as to suit the terms and descriptions of the standard text-books of the day.

I am indebted to Dr. Lowber for the Delineations.

JOHN NEILL.

Nov. 1st, 1845. }  
295 Spruce street. }





First Pair or Olfactory.



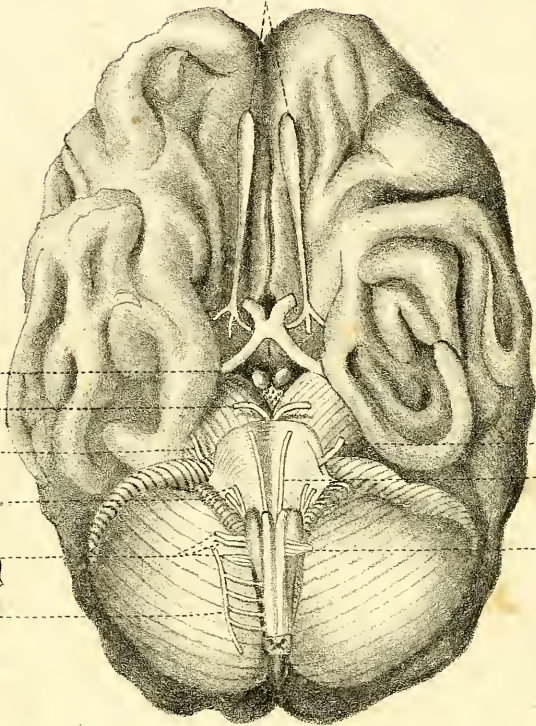

2<sup>d</sup> Pair. Optic.....

3<sup>d</sup> Pair. Motor Oculi.....

4<sup>th</sup> Pair. Trochlear.....

7<sup>th</sup> Pair. Portio Dura & }  
Portio Mollis }

8<sup>th</sup> Pair. Par Vagum, }  
Glossopharyngeal & }  
Spinal Accessory..... }

5<sup>th</sup> Pair Trigeminal

6<sup>th</sup> Pair Motor. Ext.

9<sup>th</sup> Pair Hypoglossal.

W.L. del.

# THE NERVES.

---

THERE are *Thirty-nine* pairs of Nerves which arise from the Spinal Marrow and Brain ; nine of these pairs arise from the Brain and are called *Cranial*, the remaining thirty arise from the Spinal Marrow and are called *Spinal*.

## CRANIAL NERVES AND THEIR ORIGIN.

### PLATE I.

These are designated numerically with reference to the order in which they apparently arise from the base of the Brain. They also receive names from their function and mode of distribution.

They are as follow : —

1. **Olfactorius** — The Olfactory rises by three roots, apparently from the fissure of Sylvius : actually from the anterior lobe of the brain.
2. **Opticus**. — The Optic nerve arises from the Thalamus nervi optici and the Tubercula-quadrigemina.
3. **Motor Oculi**. — The Motor nerve of the eye arises from the internal face of the Crus Cerebri.
4. **Patheticus**. — The Pathetic nerve arises from the Valve of the Brain.

5. **Trigeminus.** — The Trifacial nerve emerges from the side of the Pons Varolii near the Crus Cerebelli.
6. **Motor Externus.** — The External Motor nerve arises from the Corpus Pyramidale.
7. { **Facialis vel Portio Dura.** — The Facial nerve arises from the junction of the Corpus Restiforme and Medulla Oblongata.
7. { **Auditorius vel Portio Mollis.** — The Auditory nerve arises from the Calamus Scriptorius and Corpus Restiforme.
8. { **Glosso-Pharyngeus.** — The Glosso-Pharyngeal nerve arises in the fissure between the Corpus Olivare and Corpus Restiforme.
8. { **Pneumogastricus vel Vagus.** — The Pneumogastric nerve arises from the same fissure as the Glosso-Pharyngeal, but behind that nerve.
8. { **Accessorius.** — The Spinal Accessory nerve arises by numerous filaments from the Medulla Oblongata and Medulla Spinalis.
9. **Hypoglossus.** — The Hypoglossal nerve arises in the fissure between the Corpus Pyramidale and the Corpus Olivare.

## CRANIAL NERVES.

*Course and Distribution.*

## I. OLFACTORIUS.

## PLATE II., FIG. I.

It passes forwards from its root on the under surface of the anterior lobe of the brain, and converges gradually towards its fel-



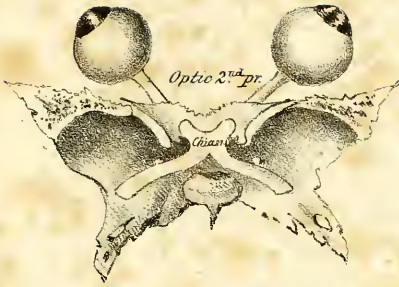

Fig. 2<sup>d</sup>

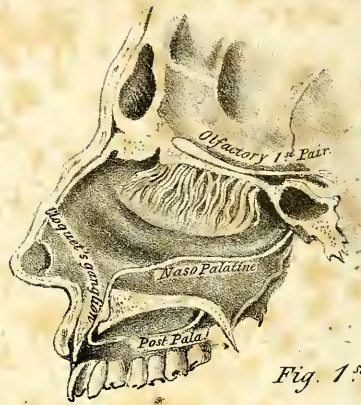

Fig. 1<sup>st</sup>

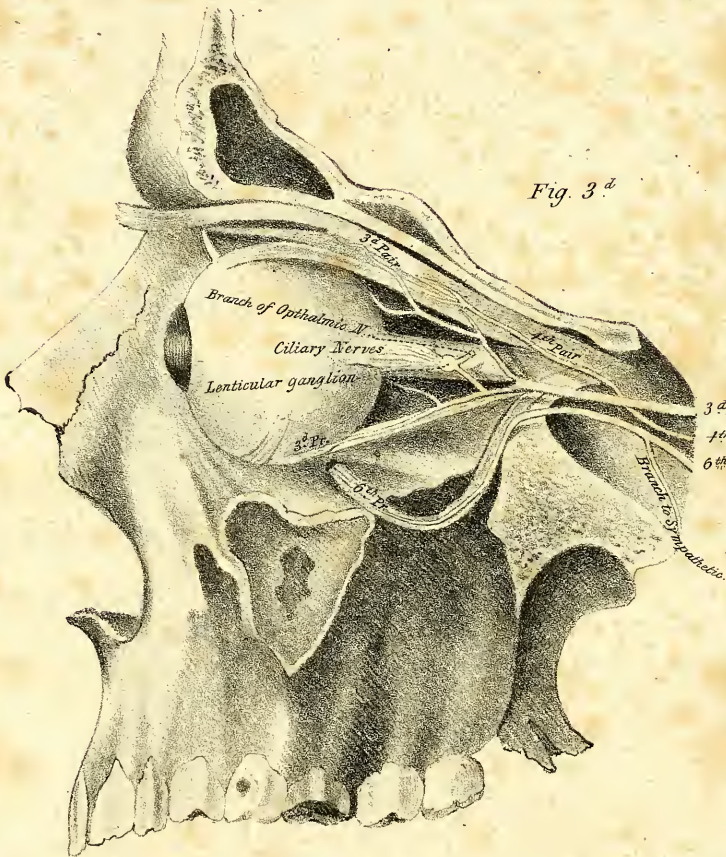

Fig. 3<sup>d</sup>

3<sup>rd</sup> Pr. Motor Oculi.  
 4<sup>th</sup> Pr. Patheticus.  
 6<sup>th</sup> Pr. Motor Ext.

W.L. del.

low, so as to reach the cribriform plate of the ethmoid bone. The anterior extremity is enlarged into what is called the Bulb, from which proceed filaments which penetrate into the nose through the perforations of the Cribriform plate, and spread themselves on the Schneiderian membrane. It is exceedingly soft and pulpy in its whole length.

## II. OPTICUS.

PLATE II., FIG. 2.

The optic is a large and flattened nerve, which passes forwards and inwards in front of the tuber cinereum, joining its fellow and forming the *Chiasm*, which resembles the letter X. It afterwards penetrates the orbit, through the Foramen Opticum of the sphenoid bone, and joins the retina of the eye.

## III. MOTOR OCULI.

PLATE II., FIG. 3.

This nerve proceeds from its origin towards the external margin of the cavernous sinus; and, penetrating into the orbit, through the Sphenoidal Foramen, it divides into two large branches, which are distributed to most of the muscles of the eye-ball. It also sends a short branch into the posterior margin of the *Lenticular* or *Ophthalmic* ganglion. This ganglion is situated at the outer side of the optic nerve, in the orbit of the eye, and is about one line in diameter, being flattened. Two nerves concur to form it — the branch just alluded to from the 3d pair, or Motor Oculi, and the Ramus Ciliaris, which comes from the Ophthalmic branch of the 5th, or Trigemini. From this ganglion arise most of the ciliary nerves, which are about

20 in number, and are spent upon the choroid coat of the eye and the iris.

#### IV. PATHETICUS.

##### PLATE II., FIG. 3.

The Trochlearis or Pathetic is the smallest cranial nerve, being not larger than a sewing thread. Having got into its canal of dura mater, it passes through the Cavernous Sinus, and then enters the orbit through the Sphenoidal Foramen. It is distributed upon the superior oblique muscle of the eye, having entered it near its middle.

#### V. TRIGEMINUS.

##### PLATE III.

This is one of the largest nerves ; it has formed upon it, in a canal of dura mater, a large ganglion, called the Ganglion of Casser, and then divides into three large trunks called Ophthalmic, Superior Maxillary, and Inferior Maxillary Nerves.

1. OPTHALMIC.— The first branch of the Trigeminus passes through the Cavernous Sinus, and enters the orbit through the sphenoidal foramen. While in this foramen it divides into three branches, called Nasal, Frontal, and Lachrymal.

The Nasal branch of the Ophthalmic ascends towards the internal face of the orbit. It gives off a branch called *Ramus Ciliaris*, which joins the Lenticular Ganglion, which was referred to in the description of the third pair. Afterwards it gives off a branch called *Internal Nasal*, which enters the cavity of the cranium through the anterior orbitary foramen, and then passes into the nose, through the most







anterior perforation of the cribriform plate, descending in a groove upon the under surface of the nasal bone to the Schneiderian membrane. The remainder of this nerve is spent upon the muscles, eye-lids, conjunctiva, &c.

**The Frontal** is the largest branch of the Ophthalmic. It divides into two filaments, one of which emerges from the orbit through the super-orbital foramen, and the other passes out near the trochlea. It supplies the muscles and integuments of the forehead and scalp.

**The Lachrymal** traverses the external side of the orbit and supplies the lachrymal gland. It sends some filaments also to the surrounding structures.

**2. SUPERIOR MAXILLARY.**—This nerve leaves the Ganglion of Hasser, and, passing through the Foramen Rotundum of the Sphenoid Bone, enters the pterygo-maxillary fossa. It divides into two large branches, called Infra-orbital and Pterygo-palatine.

**The Infra-orbital** passes forwards, and gives off a branch called *Posterior dental*, which supplies three molar teeth, and a part of the antrum and the gums. The infra-orbital, in its course through the canal, sends off *anterior dental* nerves to the remaining teeth and gums. It emerges at the infra-orbital foramen of the superior maxillary bone, being divided into numerous filaments which supply the skin and muscles of the face.

**The Pterygo-palatine** descends as a single or double trunk to the outside of the sphenopalatine foramen, and there forms the *Ganglion of Meckel*, from which proceed several branches, viz., the *Sphenopalatine* branches, which enter the nose through the Sphenopalatine Foramen; one of which is exceedingly long, and called *Naso-Palatine*, it descends

through the Foramen Incisivum to the roof of the mouth, where, with its fellow, it forms the Naso-palatine, or Cloquet's ganglion, Plate II., Fig. 1.

The *Posterior palatine* nerve descends from Meckel's ganglion through the posterior palatine foramen to the Palate and Fauces. Some suppose this nerve sends a branch along the roof of the mouth to the Naso-palatine Ganglion.

The *Vidian* or *Pterygoid* or *Recurrent nerve* proceeds backwards from Meckel's ganglion through the Pterygoid foramen of the Sphenoid bone. While in this foramen it divides into two trunks called the Superficial Petrous and the Deep Petrous, which enter the cavity of the cranium through the Anterior Foramen Lacerum.

The *Superficial Petrous* traverses a gutter on the superior surface of the Petrous bone, and disappears through the Vidian Foramen or Hiatus Fallopii. It adheres to the Facial nerve in the aqueduct of Fallopius, after leaving which, it traverses the tympanum, and receives the name of *Chorda Tympani*: it then emerges at the glenoid fissure or foramen, and, descending, joins the Gustatory nerve, with which it continues until it reaches the Submaxillary ganglion.

The *Deep Petrous* enters the carotid canal, and anastomoses there with the branch of the Motor Externus, or sixth pair, around the internal carotid artery to form the ganglion of Laumonier, which is usually considered as the origin of the sympathetic nerve.

3. **INFERIOR MAXILLARY**—Is the third branch of the trigeminus, and is the largest of the three. It escapes from the cranium through the foramen ovale of the sphenoid bone, and divides into anterior and posterior branches. The

anterior branches are spent upon the Masseter, Temporal, Buccal, and Pterygoid muscles. The Posterior consists of the Lingual or Gustatory, Inferior dental, and Superficial Temporal nerves.

The *Lingual* after receiving the chorda tympani at an acute angle, between the pterygoid muscles, enters the side of the root of the tongue.

The *Submaxillary Ganglion* is formed of filaments from the lingual nerve and chorda tympani. The branches from this ganglion are distributed to the Submaxillary gland, &c. The Lingual or Gustatory nerve supplies the papillæ upon the anterior portion of the tongue.

*Inferior Dental* descends between the Pterygoid muscles and enters the Posterior Mental Foramen of the Lower Jaw. While traversing the jaw, it sends numerous branches to the teeth and gums; and a large branch, called *Mental*, comes out at the Anterior Mental Foramen, which is distributed to the chin and lower lip.

*Superficial Temporal* is formed by a union of fasciculi from the Lingual and Inferior Dental. It passes outwardly, giving branches to the Parotid gland, and afterwards, in company with the Temporal Artery, is distributed to the integuments on the side of the head.

## VI. MOTOR EXTERNUS.

### PLATE II., FIG. 3.

This nerve, when passing through the cavernous sinus, sends a branch to form the ganglion of Laumonier with the Deep Petrous nerve in the carotid canal, after which it enters the

orbit through the sphenoidal foramen, and is distributed entirely upon the external rectus muscle.

## VII. FACIALIS ET AUDITORIUS.

### PLATE IV.

The seventh pair consists of two principal trunks — the Facial or Portio Dura, and Auditory or Portio Mollis.

**THE FACIAL, OR PORTIO DURA**, leaves the cavity of the cranium by entering the Internal Meatus Auditorius of the temporal bone, in which it is accompanied for a short distance by the deep petrous which becomes the Chorda Tympani nerve. It escapes from the temporal bone at the stylo-mastoid foramen, and assumes a radiated form, to which the name of Pes Anserina is given, the filaments of which are denominated as follow :

**Post-Auricular.** — This extends from the Stylo-mastoid Foramen to behind the centre, supplying the muscles, integuments, &c. It also sends off anastomotic branches downwards.

**The Facial** then penetrates the Parotid Gland, in which it divides into several branches ; several of which are called

*Temporo-facial.* — These are distributed to the muscles on the upper part of side of the head.

*Buccal.* — These are three in number and supply the muscles of the cheek.

*Cervico-facial.* — This branch descends to join the anastomosis formed by the three superior cervical nerves, frequently called Cervical Plexus. The Facial nerve is said not to supply the skin.



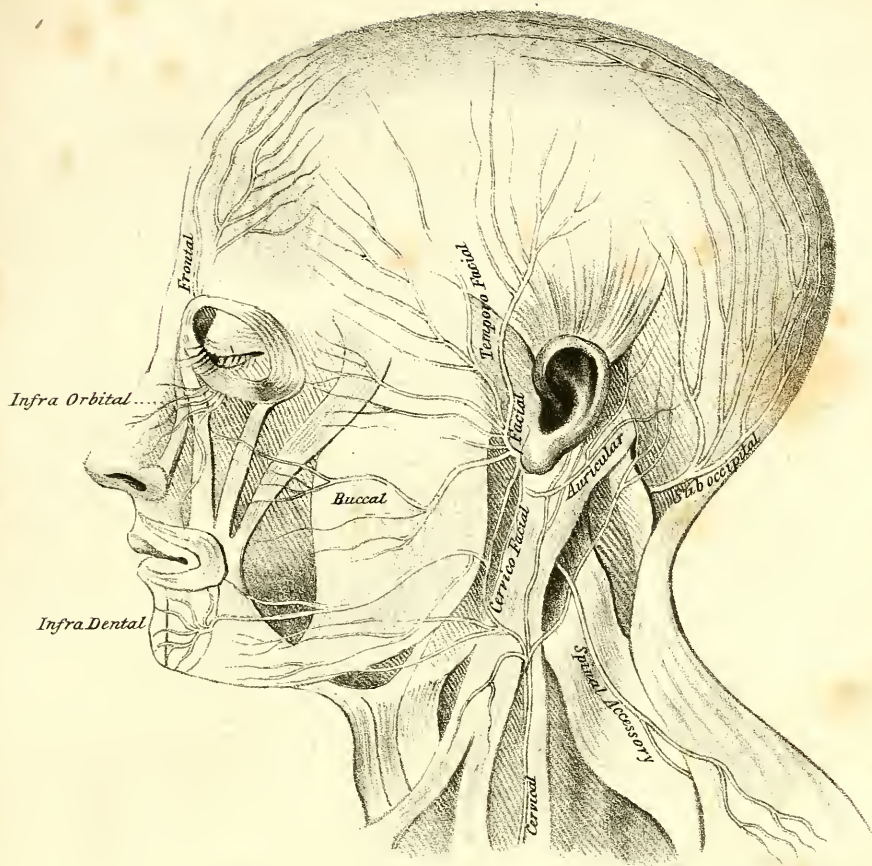

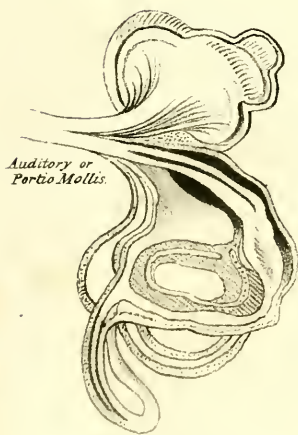

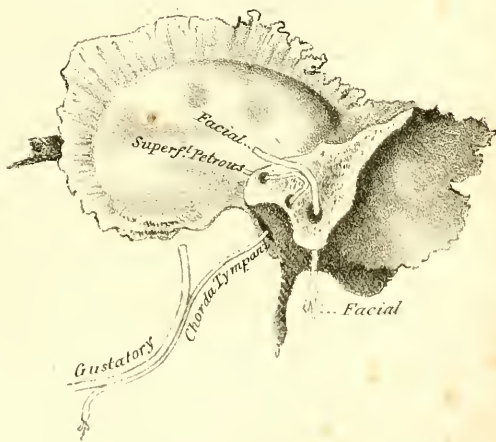

W.L. del.









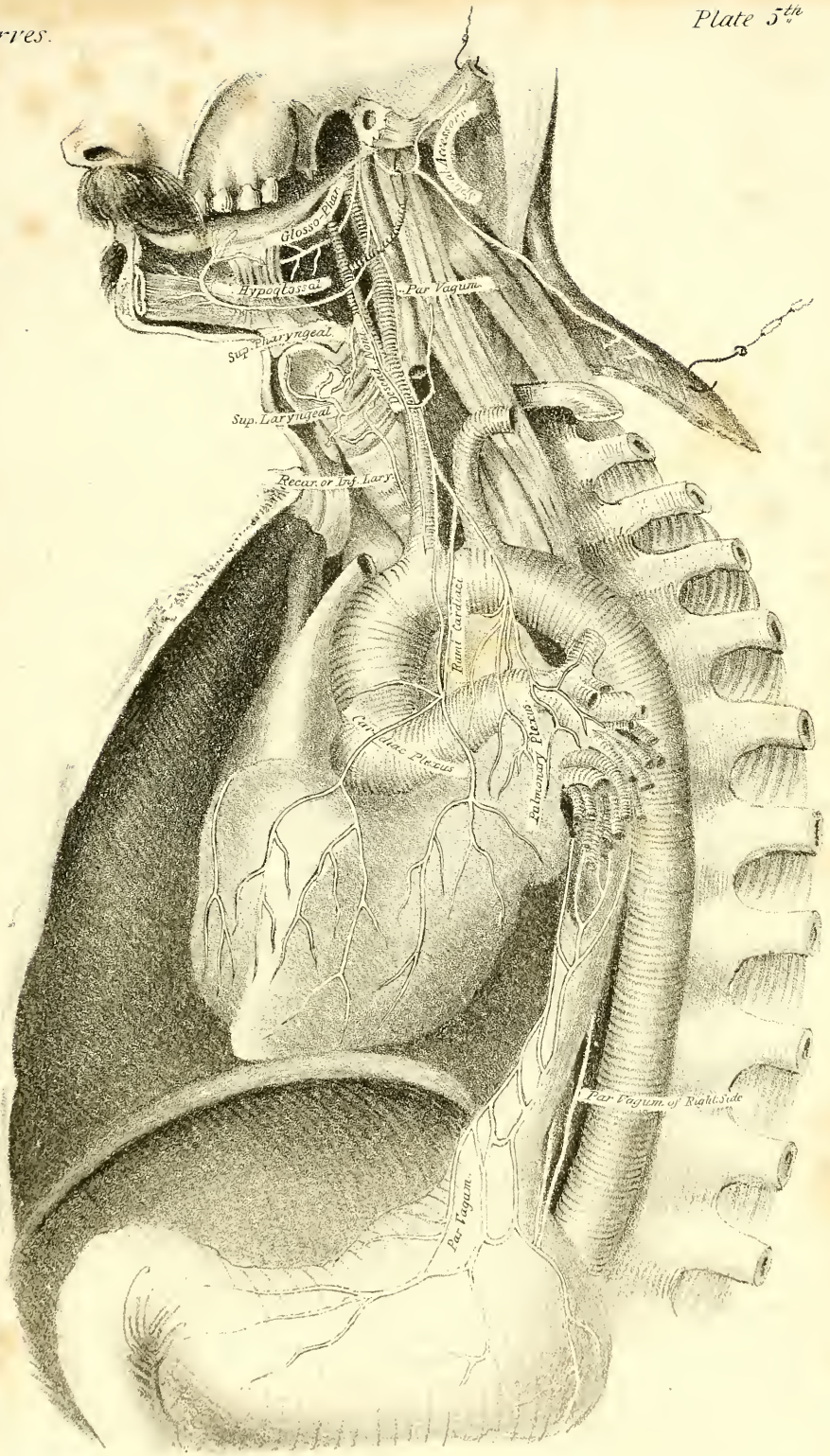

**AUDITORY OR PORTIO MOLLIS.**— This nerve enters the Meatus Auditorius Internus with the Portio dura. It is distributed to the Labyrinth, &c., of the Internal Ear. Refer to Plate IV., Fig. 2.

### VIII. GLOSSO-PHARYNGEAL, PNEUMOGASTRIC, AND SPINAL ACCESSORY.

#### PLATE V.

The Eighth nerve escapes from the cavity of the cranium through the posterior foramen lacerum, in company with the Internal Jugular vein from which it is separated by a small spine of bone. It consists of three principal trunks, viz. :

**GLOSSO-PHARYNGEAL.**— This nerve, after leaving the base of the cranium, is separated from the Pneumogastric by the Internal Jugular vein. It is directed downwards and forwards between the Internal Carotid Artery and the Stylo-Pharyngeus muscle, afterwards between the latter and the Stylo-Glossus muscle : it accompanies the latter to the side of the root of the Tongue. It supplies the Papillæ of the base of the Tongue, the Tonsils, and Soft Palate. It also sends branches to the muscles of the Tongue and Pharynx, and to the Pharyngeal Plexus of the Sympathetic and Pneumogastric nerves.

**PNEUMOGASTRIC.**— This nerve is frequently called Par-vagus, and is closely united to the other branches of the eighth pair and ninth pair, after its exit from the cranium. It descends the neck between the Internal Carotid Artery and the Internal Jugular vein, and is enveloped in their sheath. At the root of the neck, upon the right side, it passes in front of the Subclavian Artery, but on the left, it crosses the root of the Subclavian and the arch of the Aorta. It is then directed backwards and downwards into the cavity of the Thorax, and becomes connected with the root of the

Lung, after which it applies itself to the Œsophagus, and follows it through the Diaphragm to the Stomach : the Par-vagus of the left side is on the anterior surface of the Œsophagus, and that of the right side on its posterior surface. It gives off three sets of branches, viz. : Cervical, Thoracic and Abdominal.

**Cervical Branches.** — These are in the Neck, and are three in number.

*The Superior Pharyngeal.* — It anastomoses with the Glosso-Pharyngeal and forms the Pharyngeal Plexus on the middle constrictor of the Pharynx. A filament called Inferior-Pharyngeal sometimes arises from the Par-vagus, below the Superior, and is spent upon the Pharynx. There is an enlargement and softening of the Par-vagus nerve at the origin of the Pharyngeal branches, which is called the *Gangliform Plexus*.

*Superior Laryngeal.* — It arises from the Gangliform Plexus, anastomosing the Pharyngeal Plexus, &c., and divides into two branches, which supply the Mucous Membrane of the Larynx and Vocal muscles.

In its descent, the Par-vagus gives off, at the lower part of the neck, two or three filaments called *Rami Cardiaci*. These reach the arch of the Aorta and anastomose with the Superficial Cardiac nerve.

*Inferior Laryngeal.* — This is often called *Recurrent Laryngeal*. On the right side it arises from the Par-vagus after the trunk has passed in front of the Subclavian Artery. It then winds around the Subclavian, forming a loop : upon the left side it forms a loop around the Aorta. Ascending upon the side of the Trachea and Larynx, it is distributed to its muscles. It also gives off branches called *Cardiac*, *Pulmonary*, *Œsophageal*, &c.

**Thoracic Branches.** — These branches of the Par-vagus are the *Tracheal*, which form

*The Anterior Pulmonary Plexus.* — from which branches are sent to the Lung along the course of the Pulmonary Artery.

*The Posterior Pulmonary Plexus* — is formed by several filaments of the Par-vagus and Sympathetic. Its branches pass through the Lung along with the Bronchial tubes, and are distributed to its mucous membrane and glands.

**Abdominal Branches.** — The Par-vagus of the right and left sides form a plexus around the cardiac orifice of the stomach. The right nerve is then distributed along the lesser curvature and posterior face of the stomach, anastomosing with the gastric plexus and solar plexus. The left supplies the anterior face of the stomach and its lesser curvature, anastomosing with the nerve of the right side and gastric and solar plexuses.

**SPINAL ACCESSORY.** — The Accessory nerve is directed outwards and backwards, and divides into two branches. The internal branch gives filaments to the superior pharyngeal nerve. The external descends for about two inches behind the internal jugular vein, and afterwards pierces the sterno-cleido-mastoid muscle at the junction of its upper and middle thirds. It is augmented by branches from the second and third cervical nerves, and is distributed by numerous filaments to the trapezius muscle.

## IX. HYPOGLOSSAL.

### PLATE V.

This nerve adheres for an inch to the pneumogastric nerve. It crosses the external carotid artery, just below the origin of the occipital artery, making a large curve below the digastric muscle, and ascends to the tongue, being concealed

by the mylohyoid muscle. As it crosses the carotid artery, it sends off a large branch called *Descendens Noni*, which descends upon the sheath of the vessels upon the neck, anastomosing with the cervical nerves, and then supplies the sterno muscles. The hypoglossal nerve is distributed to the muscles of the tongue.

## SYMPATHETIC NERVE.

### PLATE VI.

This nerve consists of a chain of ganglions placed upon the sides of the bodies of the vertebræ, extending from the base of the cranium to the end of the sacrum. They are united to each other by filaments, and also to the anterior trunks of the spinal nerves. The origin of the sympathetic nerve is generally described as the ganglion of Laumonier, which is formed in the carotid canal by a branch of the fifth pair, called Deep Petrous, with a branch of the sixth pair, or Motor Externus. The anastomosis of Jacobson shows the sympathetic to be from the ganglion of Ribes, which is formed upon the anterior communicating artery in the middle of the base of the brain. This anastomosis is exhibited in Plate VI., Fig. 2. The ganglions of the sympathetic are placed opposite the intervertebral spaces throughout the spine, with the exception of those of the neck, which are but three in number, viz. :

**SUPERIOR CERVICAL GANGLION.** — Varies considerably in its size and extent, commencing opposite the second vertebræ, and reaching to the third or fourth. It sends off branches of a reddish colour, which are extremely soft, and hence are called *Nervi Molles*. These are divided into Superior, Middle; and Inferior. The Inferior form by their union a cord called the *Superficial Cardiac Nerve*, which descends along the neck, and is lost in the middle cardiac nerve and contiguous anastomoses.







**MIDDLE CERVICAL GANGLION.**—Is placed between the fifth and sixth cervical vertebræ, upon the Longus Colli muscle. It sends off numerous filaments, some of which collect into a cord, which is called the *Middle Cardiac Nerve*, which anastomoses with Superficial Cardiac and Pneumogastric, and extends to the Cardiac Plexus.

**INFERIOR CERVICAL GANGLION.**—Is situated near the head of the first rib, and varies in form and size. Its branches are numerous, some of which collect into a cord, and form the Inferior Cardiac nerve, which is blended with the Cardiac Plexus on the right side, and with the Middle Cardiac nerve on the left. The Cardiacs of the right side are more constant than those of the left.

#### CARDIAC PLEXUS.

Is situated between the arch of the aorta and the bifurcation of the trachea. It is formed by branches from the three cervical ganglions of each side of the neck, but principally from the Middle Cardiac Nerves. It is also joined by filaments from the par-vagus, and inferior laryngeal. The branches of the Cardiac Plexus are divided into Anterior, Posterior, and Inferior. The Anterior and Posterior branches are spent about the roots of the large vessels. The Inferior branches are the largest and most abundant; and are arranged into two Plexuses, called Anterior and Posterior Coronary, from which filaments are distributed to the auricles and ventricles of the heart.

#### THORACIC GANGLIONS OF THE SYMPATHETIC.

These are twelve in number, placed at the intervertebral spaces, near the heads of the ribs. They are united to each other and to the spinal nerves. Filaments from the sixth to the ninth or tenth ganglions inclusively, form the great *Splanchnic Nerve*, which is directed downwards, and

enters the abdomen at or near the foramen aorticum of the diaphragm. Whilst in the abdomen it divides into fasciculi; upon which are formed the small ganglions which are arranged in a crescentic manner, and called the *Semilunar Ganglion*.

**Small Splanchnic Nerve** is formed by filaments of the tenth and eleventh Thoracic Ganglions. It reaches the abdomen by penetrating the crus of the diaphragm, and then divides into two branches, one of which joins the great splanchnic and the other descends to the Renal Plexus.

### SOLAR PLEXUS.

The origin of the Solar Plexus may be considered to be the Semilunar Ganglion. This ganglion is semicircular or oval, is about an inch in length, and is placed on the side of the aorta, it is composed of smaller ganglions, formed upon filaments of the splanchnic nerves. From it proceeds the *Solar Plexus*, which extends along the aorta to the cœliac and to the emulgent artery, and is common to both sides. From it are derived several smaller plexuses, accompanying the large arterial trunks, from which these several intertextures derive their names; — for instance, the *Hepatic Plexus*, supplying the liver, gall-bladder, &c., surrounding the Hepatic Artery. The *Splenic Plexus* surrounding the Splenic Artery supplies the Spleen. *The Superior Mesenteric — Renal, Inferior Mesenteric, &c.*

### HYPOGASTRIC PLEXUS.

#### PLATE VI.

Is situated in the lower part of the pelvis, and is formed by filaments from the lumbar ganglions through the Inferior

Mesenteric Plexus, and by means of filaments from the Sacral ganglions, which are usually three in number. This plexus is distributed upon the rectum and bladder, organs of generation, &c. The last sacral ganglion anastomoses with its fellow, forming an arch upon the front of the coccyx, whose convexity is downwards, and which terminates the sympathetic nerve.

### SPINAL NERVES.

These are usually thirty in number, and are divided into 1 suboccipital, 7 cervical, 12 dorsal, 5 lumbar, and 5 sacral. Each arises by two roots from the spinal marrow, which unite in the intervertebral foramen. Before their union, an oval ganglion is formed upon the posterior and larger *root*. After their union, they divide into posterior and anterior *trunks*. Plate VII., Fig. 2. The sacral ganglions are in the spinal canal.

**SUB-OCCIPITAL NERVE.**—This nerve is exceedingly small, and generally arises by a single root from the spinal marrow. It passes out of the vertebral cavity between the occiput and the atlas, and supplies the muscles on the back of the neck and head. Plate VI. and Plate IV., Fig. 1.

**THREE SUPERIOR CERVICAL NERVES.**—After escaping through the intervertebral foramina, they divide into anterior and posterior trunks. The posterior trunks are spent upon the muscles of the spinal column. The anterior trunks form a Plexus, branches from which supply the muscles of the neck and *cutaneous* branches which are distributed to the integuments, and an *Auricular* branch which passes behind the ear.

**PHRENIC NERVE.**—This nerve is formed from the second and third cervical, descends upon the front of the scalenus

anticus muscle, and then enters the thorax through the superior mediastinum ; passing over the pericardium is distributed to the diaphragm.

**FOUR INFERIOR CERVICAL NERVES.** PLATE VII. — The posterior branches are distributed to the muscles of the head and back. The anterior branches are larger, and descend between the scalenus anticus and scalenus medius muscles, above the subclavian artery, to form the brachial plexus.

**BRACHIAL OR AXILLARY PLEXUS.** — This plexus is formed by the junction of the four inferior cervical nerves, and the first dorsal, and extends from the scaleni muscles to the neck of the humerus, surrounding the axillary artery. It gives off the following nerves, viz. :

*Scapular.* — It passes backwards over the shoulder, through the corocoid notch of the scapula, and is distributed to the spinati muscles.

*Subscapular.* — These are usually three in number. They are distributed to the subscapularis, teres, and serratus anticus muscles.

*Thoracic.* — These are two in number, are distributed to the subclavius and pectoralis minor and major muscles and integuments.

*Axillary or Circumflex.* — It descends and winds around the head of the os humeri, running with the posterior circumflex artery, and is distributed to the deltoid muscle.

Fig. 1.

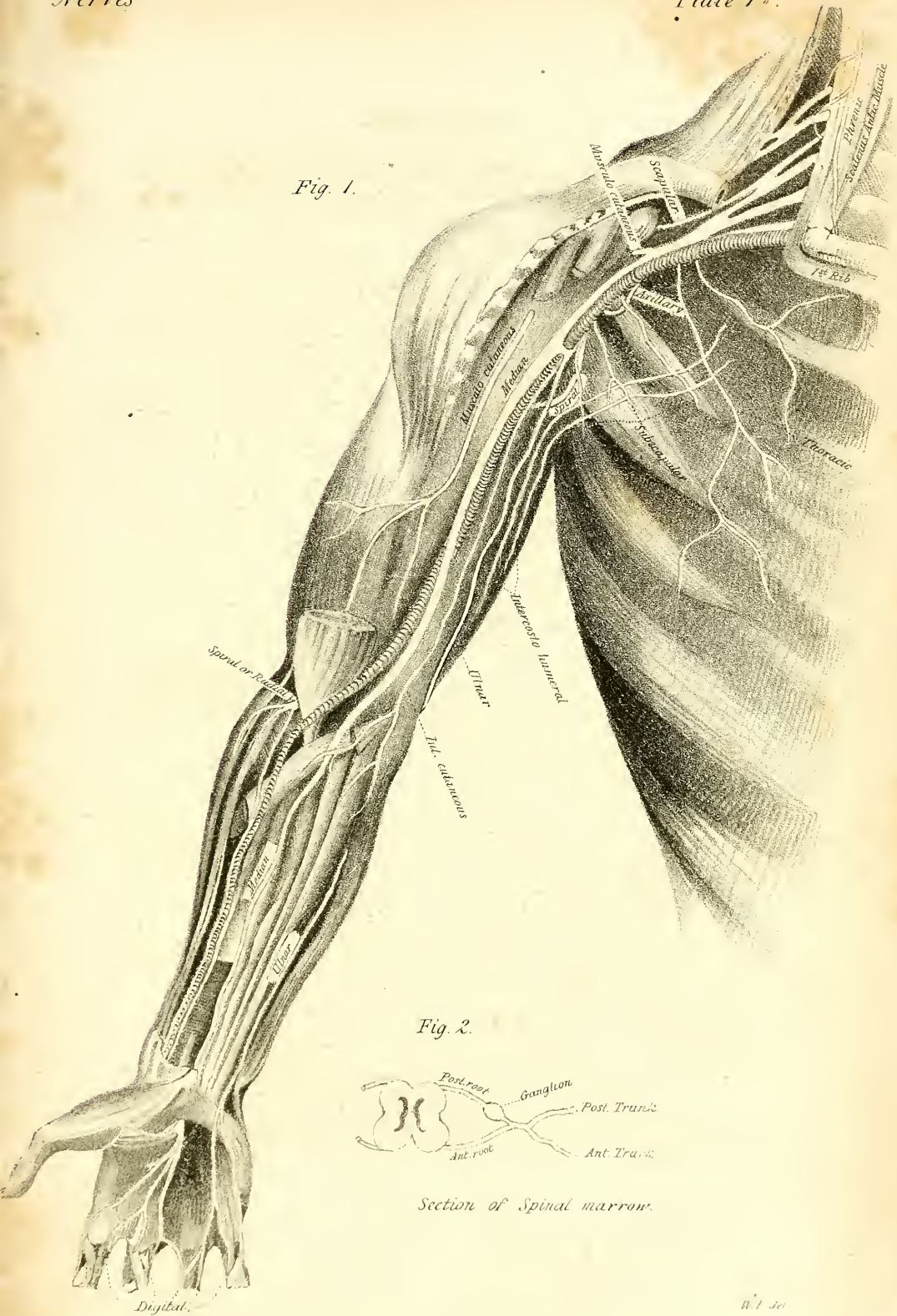

Fig. 2.



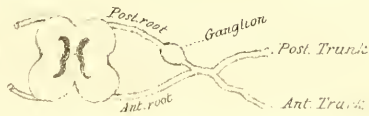

Section of Spinal marrow.



*Internal Cutaneous.* — Is a small, thin nerve, descending the arm, dividing into several branches at the elbow, and is distributed to the integuments. Some of the branches reach the hand.

*Musculo-Cutaneous* or *External Cutaneous.* — It descends and perforates the coraco brachialis. At the elbow it divides into several branches, supplying the muscles of the arm, and the integuments of the fore-arm and hand.

*Radial* or *Musculo-Spiral.* — This is very large, and winds spirally around the humerus, passing between the first and third heads of the triceps muscle, making its appearance near the external condyle. It divides into three principal trunks — Superficialis, Anterior and Posterior, and Profundus Dorsalis. They are distributed to the muscles of the arm, fore-arm, and hand.

*Median Nerve.* — This is one of the largest branches of the Brachial Plexus. It descends on the inside of the biceps muscle, firmly adhering to the brachial artery. It then passes between the two heads of the pronator teres muscle, and, descending the fore-arm between the flexor sublimis and flexor longus pollicis muscle, it passes under the annular ligament of the wrist, terminating in branches which supply each side of the thumb and fingers, with the exception of the little finger and the ulnar side of the ring finger.

*Ulnar.* — It descends the arm upon the anterior part of the triceps muscle, and passes under the internal condyle, where it is quite superficial. It gives off several branches, which supply the muscles of the fore-arm, and passing over the annular ligament of the wrist, it sends branches to each side of the little finger, and to the ulnar side of the ring finger.

**DORSAL NERVES.**— The posterior branches are distributed to the muscles of the back, and the anterior branches generally accompany the intercostal vessels in the groove at the inferior edge of each rib. They are spent upon the abdominal muscles and integuments. The *first* joins the axillary plexus, the *second* and *third* give off two branches called Intercosto-Humeral, or nerves of Wrisberg which are distributed to the integuments of the axilla and arm. The twelfth sends a branch to join the first lumbar.

**LUMBAR AND SACRAL NERVES.**— The posterior branches are spent upon the muscles of the loins and back; the anterior branches form a large plexus called Crural, which is divided into two parts called Lumbar and Ischiatic.

### LUMBAR PLEXUS,

Is formed by four superior lumbar nerves; is concealed by the psoas magnus muscle, and gives off the following branches, viz.:

*Abdomino-Crural.*— These are three in number; they arise from the upper part of the plexus, and descend obliquely over the quadratus lumborum muscle towards the crista of the ilium. They send branches to the abdominal muscles and through the rings to the pubis, and also send filaments to the integuments of the hip and thigh.

*External Spermatic* penetrates the psoas magnus muscle, upon which it descends. It sends branches to the groin and cremaster muscle.

*External Cutaneous* passes obliquely outwards over the iliacus internus muscle towards the anterior superior spinous process of the ilium, and, penetrating Poupart's ligament, is distributed to the integuments of the outer portion of the thigh.







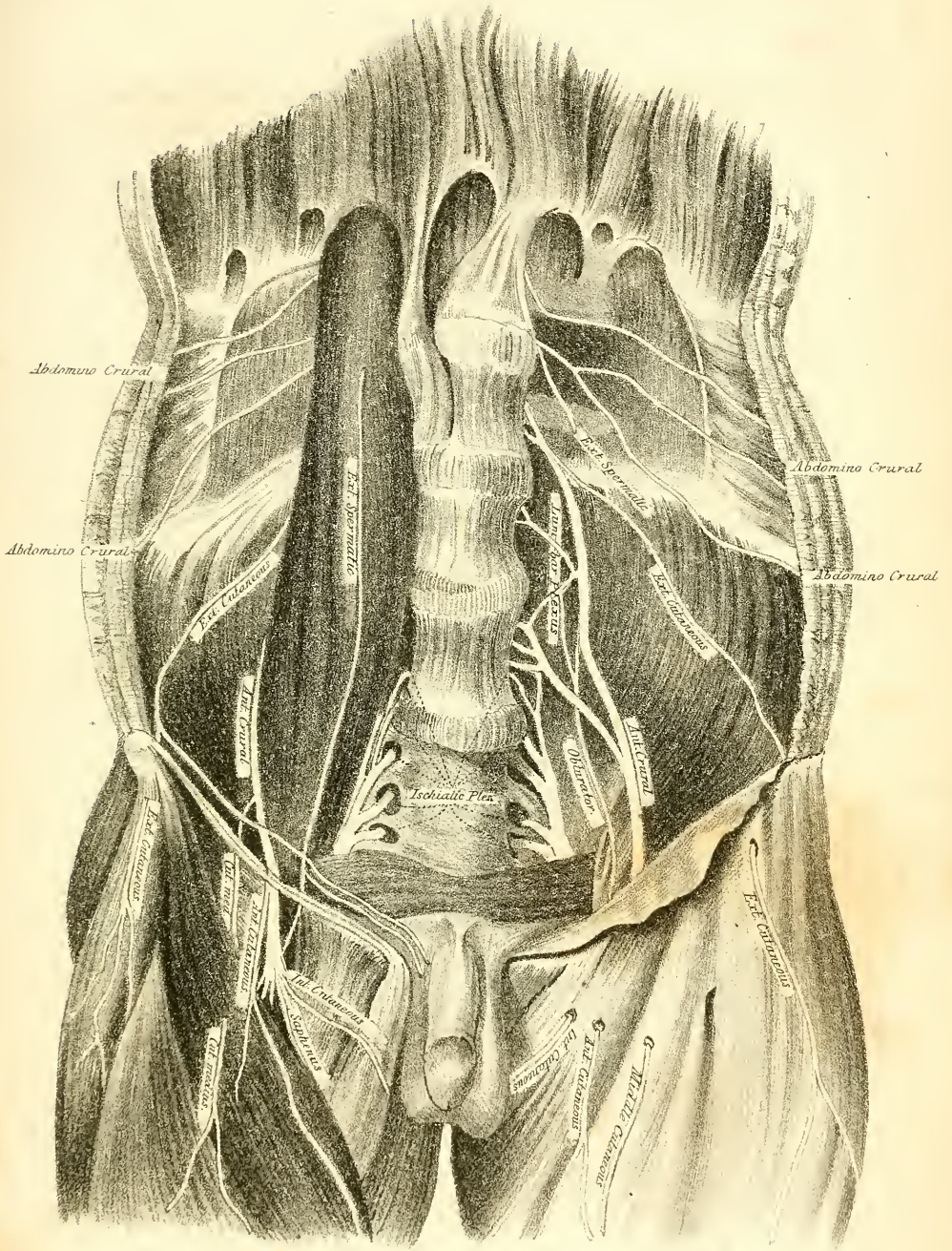

**Anterior Crural.**— Is the largest branch arising from the lumbar plexus. It passes beneath the psoas magnus muscle, and emerges from the abdomen under Poupart's ligament, about half of an inch from the outside of the femoral artery. It gives off several branches.

*Cutaneous Medius*— Arises from the anterior crural, about an inch above Poupart's ligament: descending, it penetrates the Sartorius Muscle, and is distributed to the integuments.

*Anterior Cutaneous*— Arises from the Anterior Crural, penetrates the fascia of the thigh, and is distributed to the integuments.

*Internal Cutaneous*— Is another one of the same cluster, arising from the Anterior Crural, above Poupart's ligament, and is distributed to the integuments on the inside of the thigh.

*Saphenus*— Is a filament of the Anterior Crural which accompanies the femoral artery till it perforates the adductor magnus. It then attaches itself to the saphena major vein, and is distributed to the integuments upon the inner side of the leg and foot.

**Obturator.**— Is derived from the lumbar plexus, and descends into the pelvis, from beneath the psoas magnus muscle. It then passes forward through the obturator foramen, and dividing into two branches is distributed to the adductor muscles of the thigh.

#### SCIATIC PLEXUS.

This plexus is formed by the junction of the last Lumbar and the four Superior Sacral nerves. It is situated in the back

portion of the pelvis, and in front of the Piriformis Muscle. The fifth and sixth — if the latter should exist — are distributed to the muscles about the anus. This plexus gives off the following branches :

*Gluteal.* — These are two in number ; one passes out of the Sciatic notch, above the Piriform Muscle, and the other below it. They are distributed to the Glutæi Muscles.

*Superior Long Pudental.* — It accompanies the Internal Pudic artery, between the two Sacro-Sciatic ligaments, and is distributed to the Perinæum and organs of generation.

*Inferior Long Pudental* — Passes under the tuber of the Ischium, and is distributed to the Glutæus Maximus, and to the external parts of the organs of generation.

*Posterior Cutaneous* — Is given off from the plexus in common with the Inferior Pudental ; descends the back of the thigh, and is distributed to the skin and Superficial Fascia.

**SCIATIC OR ISCHIATIC.** — Is the largest nerve in the body. It escapes from the Pelvis through the Sacro Sciatic notch, above the ligaments and between the Piriformis and Geminus Superior Muscles. It descends the back of the thigh beneath the Biceps Flexor Cruris muscle, and below the middle divides into two large trunks, called Peroneal and Popliteal ; previous to which, however, it gives off several cutaneous and muscular branches of small size.

**Peroneal.** — Extends from the bifurcation of the Sciatic, towards the External Condyle, and gives off the two following branches :





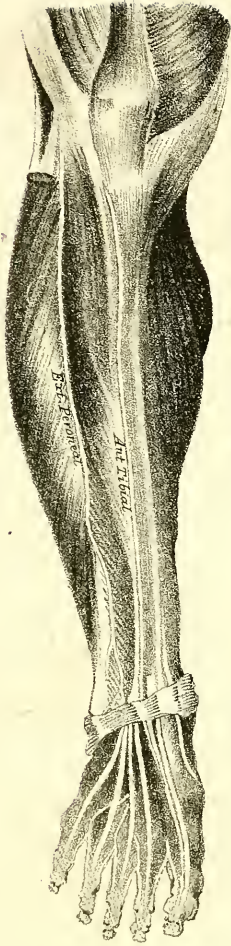

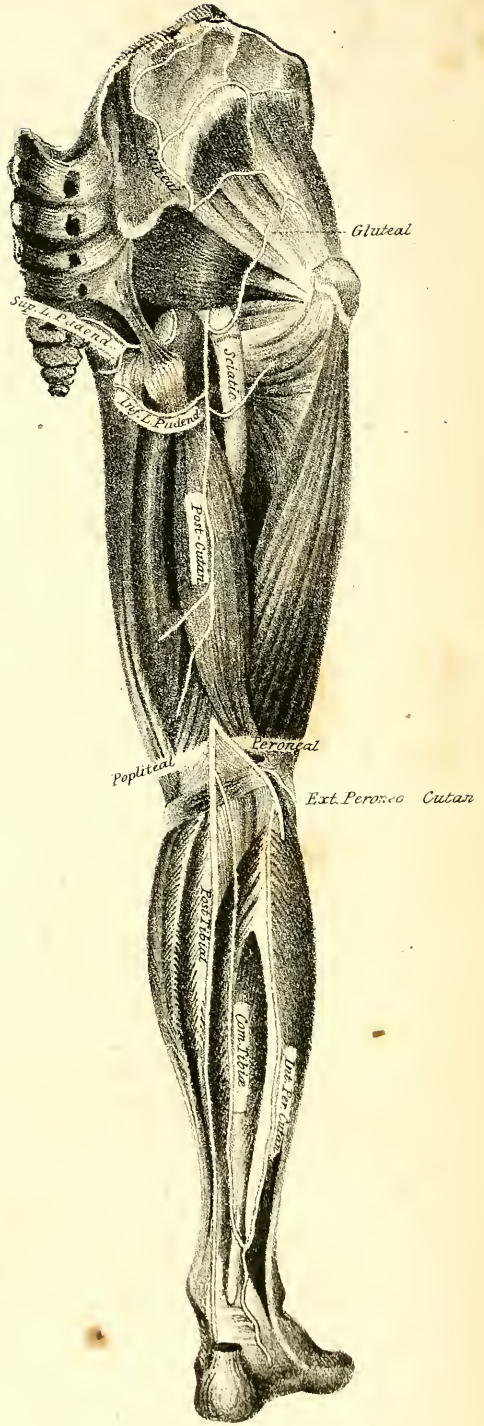

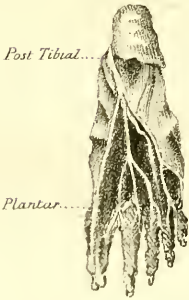

*External Peroneo-Cutaneous* — Is spent upon the skin over the fibula.

*Internal Peroneo-Cutaneous* — Descends under the external head of the Gastrocnemius, and near the ankle, joins the Extensus Saphenus or Communicans Tibiæ, which is a branch of the Posterior Tibial. The Peroneal thence is directed towards the head of the Fibula, and divides into two large branches, viz. :

*External Peroneal* — Descends from the head of the Fibula, giving off filaments to the muscles arising therefrom. At the lower part of the leg it becomes Superficial, and gives off cutaneous branches about the External Malleolus, instep and toes.

*Anterior Tibial.* — Commences at the bifurcation of the Peroneal ; passing under the heads of the muscles, reaches the Interosseous ligament, upon which it descends in company with the Anterior Tibial artery. It is distributed to the muscles and integuments upon the upper surface of the foot, one branch descending to the sole in company with the Pedal artery.

*Popliteal.* — Descends between the heads of the Gastrocnemius, and then perforates the Soleus muscle. Below the knee it receives the name of Posterior Tibial.

*External Saphenus.* — Is given off from the Popliteal ; descending anteriorly and near the ankle, is joined by the Internal Peroneo-Cutaneous. The common trunk thus formed, passes behind the External Malleolus, and gives off cutaneous branches to the foot and toes.

*Posterior Tibial.* — Descends upon the back of the leg under the Triceps Suræ Muscle, in company with the Posterior Tibial

artery: it gives off numerous muscular branches, and passing under the sinuosity of the os calcis, it divides into the following:

*External Plantar.* — Accompanies the External Plantar artery along the outer edge of the sole of the foot. It sends off branches to the muscles of the sole, to the little toe, and to the outer side of the next toe.

*Internal Plantar.* — Is larger than the external, and passing along the inner edge of the foot, is distributed to both sides of the three inner toes and the inside of the fourth toe.

FINIS.



*Just Published by*  
**BARRINGTON & HASWELL,**  
**OUTLINES OF THE ARTERIES,**  
WITH SHORT DESCRIPTIONS:  
DESIGNED FOR THE USE OF MEDICAL STUDENTS.

By JOHN NEILL, M.D.,

Demonstrator of Anatomy in the University of Pennsylvania; Physician to Wills's  
Hospital; Lecturer on Anatomy; Member of the Philadelphia  
Medical Society, etc., etc.

Coloured Engravings.

\* \* \* This beautiful little work is a perfect chart; where the artery and its name are seen side by side.

"This book should be in the hand of every medical student. It is cheap, portable, and precisely the thing needed in studying an important, though difficult part of Anatomy."—*Boston Med. and Surg. Journ.*

"Its chief excellency, however, is its mode of reference, in which it differs from the usual method of numbering the different vessels, and referring to their numbers in the accompanying explanation."—*Med. Exam.*

"The drawings are very distinct and well coloured. The idea of this work was a happy one, and, we trust, for the benefit of students, that the author will extend it to the veins, nerves, &c."—*Amer. Jour. Med. Sciences.*

"As a help to the Medical Student, we can cheerfully recommend it."—*Western Lancet.*

*Extract from a Letter of Prof. Webster, dated GENEVA, Oct. 13th, 1845.*

"I have examined it, and think it a very useful work, so much so that I shall recommend it to my class, and adopt the arrangement in my description of that system."



**A MANUAL OF EXAMINATIONS**  
UPON ANATOMY AND PHYSIOLOGY, SURGERY, PRACTICE OF MEDICINE,  
CHEMISTRY, MATERIA MEDICA, OBSTETRICS, ETC.  
*Designed for the Use of Students of Medicine throughout the United States.*

By J. L. LUDLOW, M.D.

1 vol. 12mo.

"In this 'Manual of Examinations' the questions are clearly put, and, with few exceptions, well and distinctly answered." "The Manual will be found to be equally available at the three schools in Philadelphia, as at the two in New York, or those of Louisville, Lexington, and Cincinnati, or of Charleston, Augusta, and New Orleans, not to mention the numerous *confreries* for teaching down East."—*Bull. Med. Science.*

"We have no hesitation in saying, that Dr. Ludlow's Manual is decidedly the best, both in relation to comprehensiveness and general accuracy, that has yet been published in this country."—*Western Lancet.*

"Dr. Ludlow discovers a minute knowledge with all the leading departments of professional lore, which he imparts agreeably. He is careful to be exact, without being redundant in any paragraph."—*Boston Med. and Surg. Journ.*

"Between all the classes whose comfort the *Student's Manual* is designed to promote, we should think it would obtain not a little currency."—*West. Journ.*

## MINOR SURGERY:

OR, HINTS ON THE EVERY-DAY DUTIES OF THE SURGEON.

By HENRY H. SMITH, M.D.,

Lecturer on Minor Surgery, Fellow of the College of Physicians, etc., etc.

Illustrated by numerous Engravings. 1 vol. 18mo. muslin.

"And a capital little book it is. . . . Minor Surgery, we repeat, is really Major Surgery, and any thing which teaches it is worth having. So we cordially recommend this little book of Dr. Smith's."—*Med. Chir. Rev.*

"This beautiful little work has been compiled with a view to the wants of the profession in the matter of Bandaging, &c., and well and ably has the author performed his labours."—*Med. Examiner.*

"To students we would particularly recommend Dr. Smith's work; and with it in their possession, they would be able to carry out to great advantage the advice of an eminent professor of a neighbouring city — 'Provide yourselves each with half a dozen rollers, and after your day's study is over, just before going to bed, amuse yourselves by bandaging each other. It is the only way to acquire an art, ignorantly underrated, but of immense importance.'"—*Boston Med. and Surg. Journ.*

"This is an excellent Treatise on Bandaging, and will prove of great assistance to the student and to the country practitioner." "The book is very handsomely illustrated with a great number of excellent wood-cuts. The paper and type are good. We repeat, in conclusion, our very favourable estimation of its merits."—*Med. Exam.*

"We venture to predict for this little volume a successful career, for we have here a *means* adapted to an *end*." "Here are furnished to the student all the various inventions and modifications of bandages and apparatus, more especially by the American Surgeons, Physick, Dorsey, Gibson, Barton, Coates, Hartshorne, and N. R. Smith."—*N. Y. Jour. of Med.*

"We have no hesitation in asserting, that it is an excellent, we were going to say indispensable, aid to all those who wish to qualify themselves for the practice of surgery."—*Bull. of Med. Science.*

---

## MIDWIFERY AND DISEASES OF WOMEN.

Robert Lee.

LECTURES ON THE

## THEORY AND PRACTICE OF MIDWIFERY.

DELIVERED IN THE THEATRE OF ST. GEORGE'S HOSPITAL.

By ROBERT LEE, M.D., F.R.S.,

Fellow of the Royal College of Physicians, London; Physician to the British Lying-in Hospital; and Lecturer on Midwifery at St. George's Hospital.

Illustrated with numerous Wood Engravings. 1 vol. 8vo.

"Dr. Lee's former reputation for large practical knowledge of obstetrics is fully sustained in the present work." "The style is plain and clear, and the facts and cases are presented with due succinctness. One important feature is the introduction of tables of the results of certain operations, as of craniotomy, and of certain diseases of the puerperal state, as puerperal fever; which constitute a statistical basis for future observations and a present support for active and available practice."—*Bulletin of Medical Science.*

"Dr. Lee is too good and sensible an author to be reviewed. He should be read. He has already, though but a young man, become illustrious by his earlier works."—*Philad. Med. Exam.*

"We can cheerfully commend it to the notice of students of medicine."—*Western Lancet.*

"It is the production of a highly cultivated and practical mind, and has been elaborated with a degree of judgment and care which must render the Lectures a valuable record of professional learning and experience."—*Western Journal of Med. Sciences.*

"While they are well adapted for the instruction of the student of midwifery, the Lectures of Dr. Lee may be consulted by the young practitioner with much satisfaction and profit. The wood engravings, by which the text is accompanied, are well executed, and communicate a very accurate idea of the subjects they are intended to illustrate."—*Amer. Jour. Med. Science.*











